Human Tooth



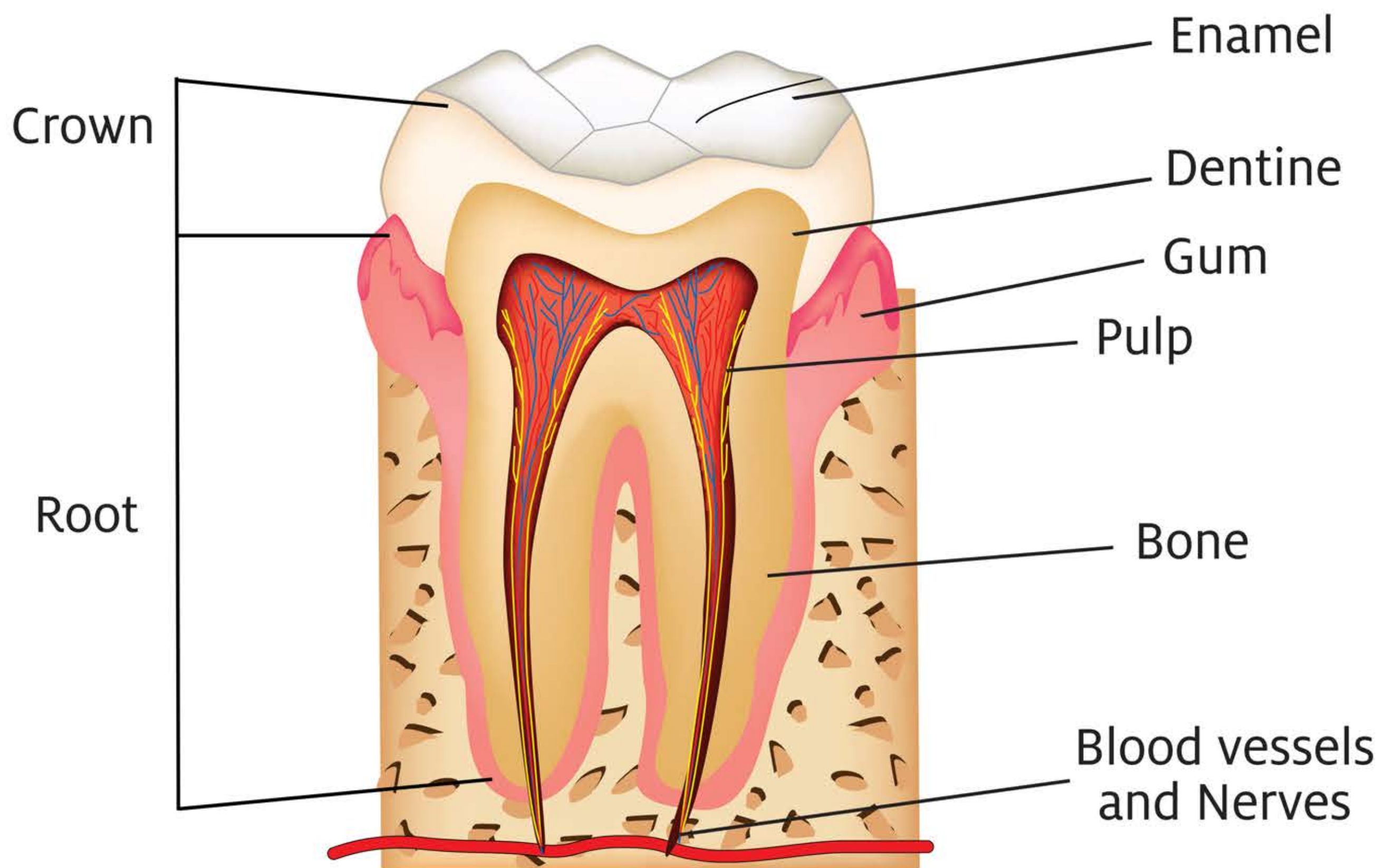

Anatomy of Tooth



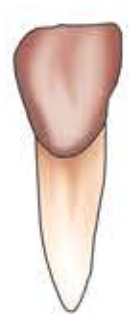

Incisor



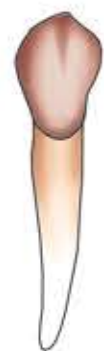

Canine

Premolar

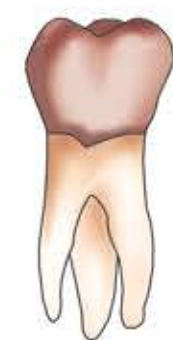

Molar

Types of Teeth



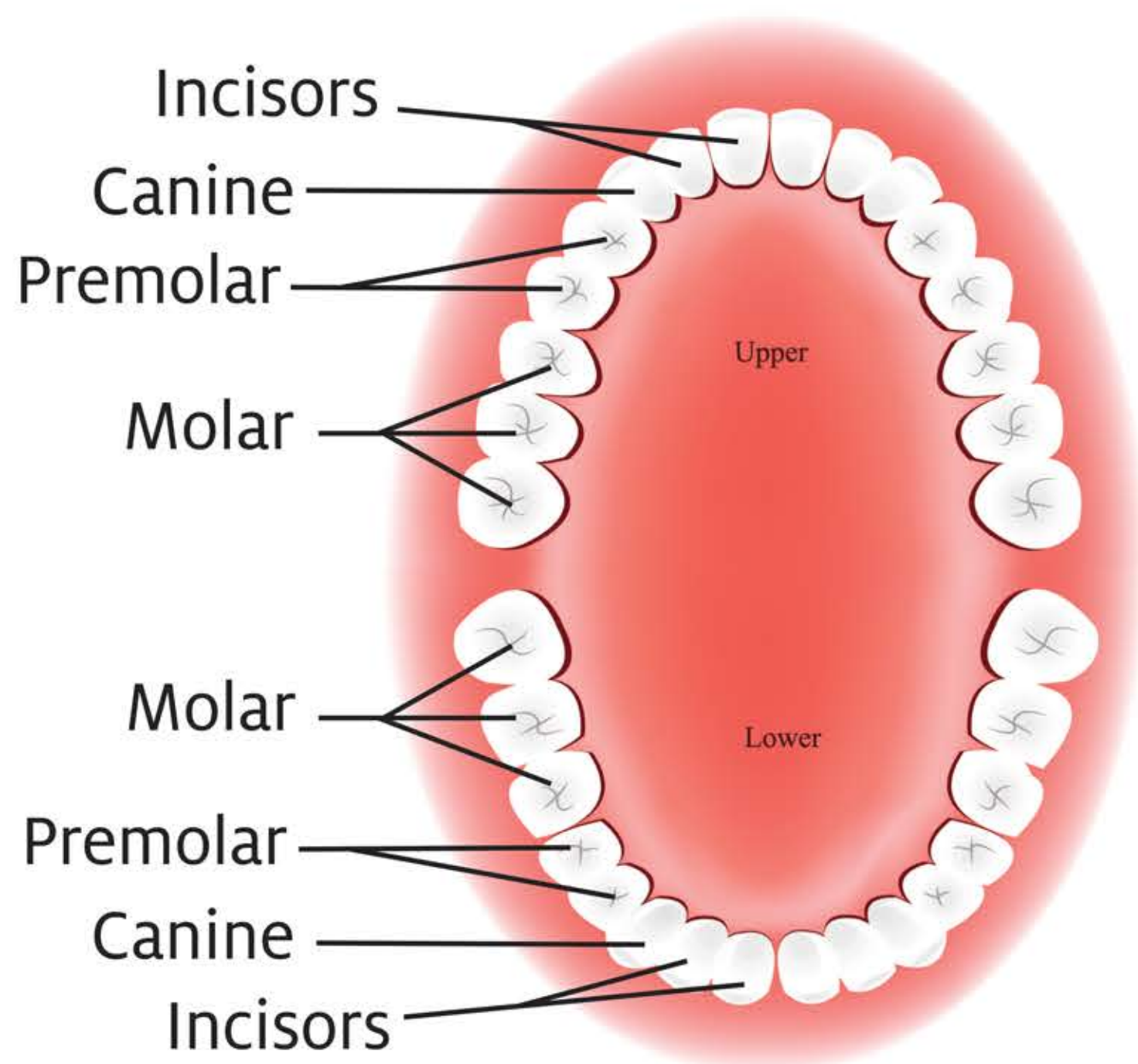

(a) Adult



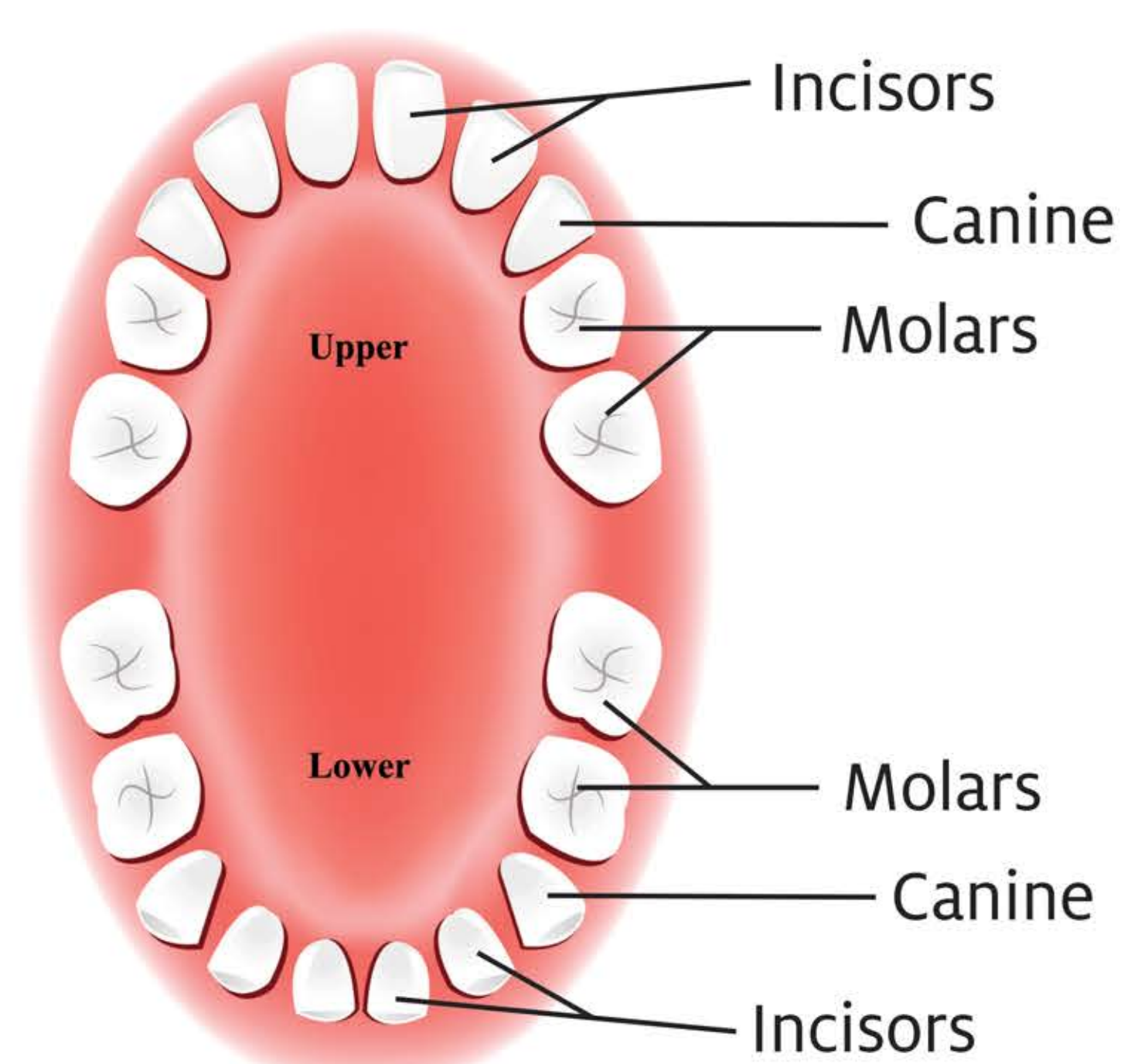

(b) Child

Dental Arrangement